

# NEGATIVE PRESSURE Wound therapy journal

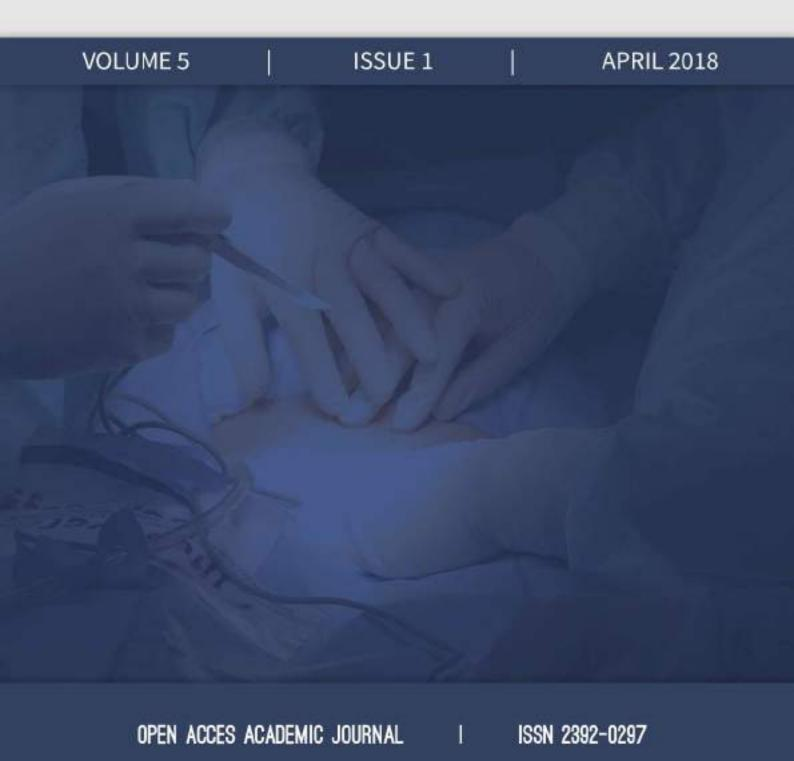

### JOURNAL EDITORIAL BOARD

Editor in Chief		Prof. Marciniak Ryszard	Poznań, Poland
Prof. Tomasz Banasiewicz	Poznań, Poland	Prof. Niezgoda Jeffrey A.	West Allis, USA
Statistics Editor		Prof. Malinger Stanisław Prof. Oszkinis Grzegorz	Poznań, Poland Poznań, Poland
Prof. Elżbieta Kaczmarek	Poznań, Poland	Prof. Pramod Kumar	Saudi Arabia
Managing Editor	Fozilali, Folalid	Prof. Georgi Popivanov,	Sofia, Bulgaria
Wojciech Francuzik	Poznań, Poland	Prof. Runkel Norbert	Villingen-Schwenningen, Germany
Editorial Board	Fozilali, Folalid	Prof. Salomone Di Saverio,	Bologna, Italy
Prof. Becker Rolf	Koln, Germany	Prof. Sopata Maciej	Poznań, Poland
Dr. Bobkiewicz Adam	Poznań, Poland	Prof. Szmeja Jacek	Poznań, Poland
Dr. Borejsza Wysocki Maciej	Poznan, Poland	Prof. Toth Csaba	Debrecin, Ungarn
Prof. Cirocchi Roberto	Perugia, Italy	Dr. Trueman Paul	Hull, UK
Prof. Drews Michał	e , ,	Dr. Trzeciak Piotr	
	Poznań, Poland		Belchatow, Poland
Prof. Duteille Franck	Nantes, France	Prof. Siemionow Maria	Cleveland, USA
Prof. Dziki Adam	Łódź, Poland	Prof. Stojcev Zoran	Słupsk, Poland
Prof. Fraccalvieri Marco	Torino, Italy	Dr. Sukhbir Singh	New Delhi, India
Prof. Heiney Jake P.	Lambertville, USA	Prof. Szczepkowski Marek	Warszawa, Poland
Prof. Hudson Donald	Cape Town, South Africa	Prof. Szentkereszty Zsolt	Debrecin, Ungarn
Prof. Hutan Martin	Bratislava, Slovakia	Dr. Dominik Walczak	Łódź, Poland
Prof. Ichioka Shigeru	Saitama, Japan	Prof. Wallner Grzegorz	Lublin, Poland
Prof. Kościński Tomasz	Poznań, Poland	Prof. Wild Thomasz	Hamburg, Germany
Dr. Krokowicz Łukasz	Poznań, Poland	Prof. Veverkowa Lenka	Brno, Czech Republic
Prof. Krokowicz Piotr	Poznań, Poland	Prof Angel Zorraquino	Bilbao, Spain
Prof. Larichev B. Andrei	Jaroslav Russia	Prof. Zhou Ye-ping	Beijing, China
Prof Mike G. Laukoetter	Muenster, Germany	Dr. Zieliński Maciej	Poznań, Poland
Dr. Mankowski Bartosz	Poznań, Poland		· · · <b>,</b> · · · ·
	,		

### PUBLISHER

The Medigent Foundation deals with the introduction of new technologies in medicine. Mobile applications that support doctors' decisions are of particular importance to us. To date, the Foundation has completed several projects with international partners creating new solutions in the field of medicine and new technologies. We would like to invite all interested parties to cooperate: innovators, doctors and new partners, to create new tools and solutions for medicine.

Medigent - A foundation in which doctors create solutions for doctors

#### SUBSCRIPTIONS

Negative Pressure Wound Therapy Journal is published quarterly by Medigent Foundation in Poland. All content is publically aviable free of charge on the www.npwtj.com webpage. Readers who would like to be notified of new issues

may register using a form on www.npwtj.com.

### COPYRIGHT

All works published in this journal are shared under Creative Commons 4.0 Attribution Licence unless specified otherwise. Statements and opinions expressed in the articles and communications are those of the individual contributors and not the statements and opinion of the Publisher.

### DISCLAIMER

We take no responsibility or liability for any damage or injury to persons or property arising out of the use of any materials, instructions, methods or ideas contained herein. We expressly disclaim any implied warranties of merchantability or fitness for a particular purpose.

### CONTACT INFORMATION

### Address:

Negative Pressure Wound Therapy Journal, Clinic of General Surgery, Gastroenterologic Onclology and Plastic Surugery, Przybyszewskiego 49, 60355, Poznań

Telephone: +48 61-869-12-75

Fax: +48 61-869-16-84

Electronic mail: editor@npwtj.com

Web: www.npwtj.com

### **Publisher:**

Medigent Foundation NIP: 779 245 69 65 ul.Grunwaldzka 66/2 Poznań, 60-311 Poland www.medigent.org

### TRADEMARKS

Trademarked names appearing in the pages of NPWTJ are property of their owners. The following list should not be considered complete: V.A.C. is a trademark of Kinetic Concepts, Inc.; Pico is a trademark of Smith & Nephew.

> ACKNOWLEDGEMENTS Cover: Joanna Francuzik

### **SUBMISSIONS**

Editors of NPWT wellcome all authors to submit their works for publication in the NPWT journal. We provide a thorough peer review and best recogniton of your work. Send your work to our office by logging into our website: **www.npwtj.com**. Please use our online form to speed up the process. NEGATIVE PRESSURE WOUND THERAPY JOURNAL

### \_\_\_\_\_TABLE OF CONTENTS\_\_\_\_\_\_

### CASE REPORTS

CHARCOT FOOT (NEUROPATHIC ARTHROPATHY) IN DIABETES AS A "SPECIAL NEEDS FOOT". CASE REPORT OF AN
EFFICIENT NEGATIVE PRESSURE WOUND THERAPY USE.
Bartosz Cybułka
NEGATIVE PRESSURE WOUND THERAPY IN A CHRONIC RADIATION DERMATITIS OF THE SCALP.
Tomasz Banasiewicz, Wojciech Francuzik
A SIMPLE AND LOW-COST TECHNIQUE OF CREATING A NEGATIVE PRESSURE WOUND THERAPY (NPWT) MACHINE ON
THE EXAMPLE OF A SEVERE PHLEGMON OF LOWER LIMB IN LOWER SOCIO-ECONOMIC AREA.
Marcin Kiszka, Filip Kazubski, Magdalena Maj, Tomasz Banasiewicz

### Charcot foot (neuropathic arthropathy) in diabetes as a "special needs foot". Case report of an efficient negative pressure wound therapy use.

Bartosz Cybułka

### **CASE REPORT**

Abstract—Diabetes is the most common endocrine disorder of carbohydrate metabolism. If left untreated, or improperly treated, diabetes leads to multiple organ complications. One of the serious consequences of the disease is damage to the peripheral and autonomic nerves known as diabetic neuropathy. The most advanced form of neuropathy, leading to damage to the structures of the forefoot, midfoot and hindfoot, is the so-called Charcot foot, or neuropathic osteoarthropathy. Irreversible damage to the structures of the foot affects between 0,1% and 7.5% of patients with diabetes.

The optimal care for that form of foot damage is still a subject to debate. Available methods of caring for Charcot foot include invasive orthopedic treatment and conservative treatment. The use of negative pressure wound therapy may be an effective, as well as transitional, way of managing Charcot foot.

*Keywords*—Charcot neuro - osteoarthropathy, Charcot foot, diabetic foot, diabetic neuropathy, negative pressure wound therapy (NPWT)

### I. INTRODUCTION

**D** IABETES mellitus is the most common endocrine disorder. Impaired metabolism of carbohydrates leads to numerous organ complications. Epidemiologically, in 2011 there were 285 million patients with diagnosed diabetes. This number constituted 6.6% of the population aged 20–79. It is estimated that about one-third of cases still remain undiagnosed. Among them, 2.5% will develop one of the most dangerous complications of diabetic foot, which is the Charcot arthropathy.<sup>1</sup>

Osteoarticular lesions that result from disturbances of innervation, referred to as neuropathic arthropathy, were described in 1868 by Jean-Martin Charcot.<sup>2</sup>

Complicated form of diabetes is the most common cause of neuropathic arthropathy in developed countries. Any peripheral neuropathy may lead to articular lesions. Other causes that may, consequently, lead to lesions in the joint structure are: syringomyelia, poliomyelitis, injuries of the spinal cord, leprosy, alcohol abuse, multiple sclerosis, heavy metal poisoning and rheumatoid arthritis.<sup>3, 4</sup>

Manuscript received 17.07.2017; revised 28.03.2018. This work did not receive any financial support. Author declares no conflict of interest.

Author affiliations: Oddział Chirurgiczny z Pododdziałem Gastroenterologicznym Samodzielny Publiczny Zakład Opieki Zdrowotnej 62-065 Grodzisk Wlkp. ul. Mossego 3., (**BC**)

\*Correspondence to: Bartosz Cybułka: b.cybulka@wp.pl

The clinical classification of Charcot foot distinguishes the acute form of the disease, characterized by edema, redness, increased blood circulation, and increased foot temperature. Charcot arthropathy should be suspected in patients with these symptoms, without characteristic ulceration. The skin temperature of a diseased foot may be increased even by 2-6°C. Pain intensity depends on the stage of diabetic neuropathy.<sup>5</sup>

Charcot arthropathy is often diagnosed during the inactive, chronic stage when inflammatory symptoms are not present. In this phase, bones, joints and ligamentous apparatus of the foot are being continuously damaged. The use of imaging diagnostic (plain x-ray of the foot or magnetic resonance) confirms the clinical diagnosis. It is worth mentioning that the initial stage of metatarsal deformation will not be visible on a typical X-ray image in two projections. At the initial stage of the disease, magnetic resonance is the most sensitive imaging method.

In 1966, Sidney N. Eichenholtz described in his monograph cases of various osteoarticular lesions on the basis of 68 available radiograms, and introduced the term "Charcot joint".<sup>6</sup> (Tab. I)

### II. CASE REPORT

A 58-year-old patient was admitted to a surgical ward for the treatment of a massive wound located between the second and third toe of the right foot. Medical history interview revealed a long-term insulin-dependent diabetes with numerous organ complications. Previously, the patient required amputation of the hallux of the right foot and the second toe of the left foot. Before the admission, the patient was provided with ambulatory care due to a non-healing clavus located on the plantar surface. Repeated resections of the clavus did not allow to eliminate this hyperkartotic lesion and during one of the visits, after a surgical resection of the clavus, an intervention to stop bleeding from blood vessels of the plantar surface was necessary.

Advanced destructive changes of the right foot were visible on an X-ray image (Fig. 1). The radiograms revealed the loss of the foot arch, fixed, spontaneous dislocation of the metatarsophalangeal joint, and foci of decreased mineralization in the tarsal and metatarsal bones (Fig. 2). No changes were observed at the level of the ankle joint and calcaneus.

Medigent.org © DOI: 10.18487/npwtj.v5i1.24

 Table I

 CLASSIFICATION OF THE CHARCOT NEURO-ARTHROPATHY (EICHENHOLTZ 1966)

Stage	Clinical characteristics	X-ray features
Stage I (development or fragmen- tation) Stage II (coalescence)	Edema of diabetic foot. Inflammatory stage: - ode- matous, - erythematous, - hot and hyperemic foot. Gradual remission of the inflamatory skin signs. Reduction of edema.	Luxation, subluxation, dislocation of joint. Peri-articular frac- tures. Foot deformity. Decrease of diabetic foot stability. Osteoporosis, resorption, bone debris. Increase of diabetic foot stability.
Stage III (consolidation or repara- tion)	Absence of inflamatory signs, Absence edema of diabetic foot.	Consolidated remodeling and deformation of the foot bones and joints.

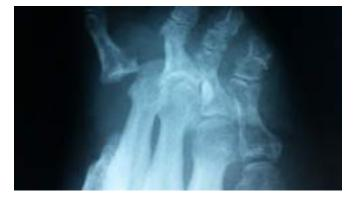

Figure 1. Displacement of the matatarsophalangeal joint (MTP). Sanders and Frykberg's classification - pattern I  $\,$ 

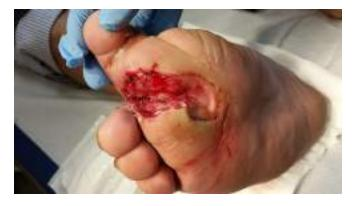

Figure 3. Management of the bleeding after initial debridement

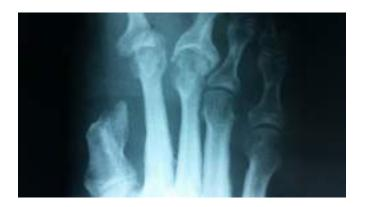

Figure 2. Previous amputation of the hallux

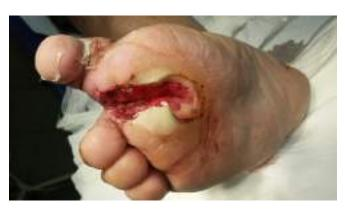

Figure 4. 1st wound dressing change after 48 hours of NPWT.

On the day of admission, after initial preparation of the bed and edge of the wound, a negative pressure dressing Vivano Tec produced by Hartmann was used. A 10 cm x 7.5 cm x 3.3 cm sponge had been modeled to the elliptic shape of the wound. Due to the fact that the wound was located between toes, it required special attention to maintain the seal of the dressing (Fig. 3).

Continuous mode of negative pressure (-125 mmHg) was applied. For better protection, the skin near the wound was covered with a stripe of silicon drape. The first dressing remained on the wound for 48 hours. During the first change of dressing, normal formation of granulation tissue and early signs of epithelialization of the wound edges were observed (Fig. 4). Negative pressure therapy was continued. The second negative pressure dressing remained intact for 72 hours. The third dressing set remained on the wound for 9 days due to full impermeability (Fig. 5). After the last 216hours course the negative pressure therapy was finished and a reduction of the total wound surface was observed, as well as a proliferation of the vital, healthy granulation tissue. The tendency of spontaneous wound edges approximation was also observed (Fig. 6).

Finally, the upper pole of the wound, between the second and third toe, was approximated with the use of an interrupted dermal suture (Dafilon 2.0). The defect, dressed in such a way, healed properly by further approximation of the wound edges (Fig. 7). No foci of necrosis, abnormal exudate, or clinical symptoms of infection were observed during the treatment of the wound. In this case, the course of healing of the wound in a deformed diabetic foot was finished successfully.

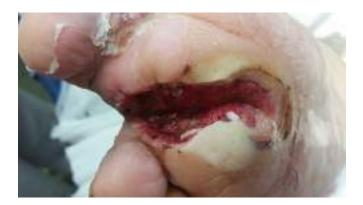

Figure 5. Granulation tissue and maceration of the epidermis

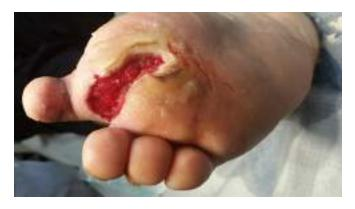

Figure 6. Evident reduction of tissue loss after 216 hours of continuous NPWT  $% \left( {{{\rm{A}}_{{\rm{B}}}} \right)$ 

### III. DISCUSSION

Peripheral neuropathy relates to 29% of patients with diabetes mellitus.<sup>7</sup> Charcot foot is a specific form of peripheral neuropathy in diabetes. Continuous destruction of nerve fibers leads to an autonomic neuropathy. Apart from hyposesthesia, blood circulation disorders and intensification of bone destruction are common this situation. The latter are due to the prevalence of osteolytic activity of osteoclasts on osteoblasts. The pathogenesis of Charcot foot is chronic, multifactorial, and progressive.

The chronic form of the disease is characterized by the reduction of edema, reduction of redness, reduction of

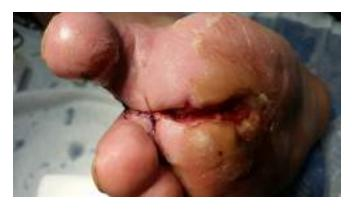

Figure 7. Postponed skin sutures in the diabetic foot

increased temperature and leads to permanent anatomical changes at the level metatarsal level. A diabetic foot deformed in this process becomes more prone to repetitive minor unnoticed injuries that can further ulcerate. Disruption of the skin continuity opens the door for infection. Infectious complications in cases of diabetic foot are the most common cause of amputations in diabetes mellitus.

Neuropathy can relate to peripheral nerves that are responsible for transferring pain stimuli, as well as autonomic nerves determining the cellular equilibrium of the bones. In the advanced form of the diabetic foot, there is a prevalence of destructive activity of osteoclasts at the expense of osteogenic activity of the osteoblasts. Autonomic neuropathy leads to an increased arterial blood inflow by impairing arteriovenous capillary connections.<sup>8, 9</sup> Clinically, increased temperature, redness of foot skin and hypervolemia occur.<sup>10–12</sup> Increased blood flow also influences the bone tissue, leading to its increased resorption with bone mineral density loss.<sup>13, 14</sup>

Peripheral neuropathy, referred to as the distal sensorimotor polyneuropathy is responsible for the loss of the protective pain, temperature, and touch sensation. A foot that is devoid of innervation is exposed to various kinds of damage that also disturb proper anatomy of the foot.

Another cause of foot damage is an increase of non-enzymatic glycation of collagen. Impaired collagen metabolism leads to the weakening of tendons, ligaments, therefore, leading to the change of foot biomechanics.<sup>15</sup>

In the case of Charcot foot, there is an increased pressure impacting the plantar surface.

Characteristic clinical symptoms of Charcot neuroarthropathy are described using the 5D acronym according to Rajbhandari:<sup>16</sup>

- joint distension
- dislocation
- debris
- disorganization
- · increased density

If observed, any symptoms from foot fully oblige to prepare X-ray image of parts of the metatarsus. Visible changes characteristic for osteoarthropathy are dislocations and subluxations of foot joints, periarticular osteoporosis, bone tissue resorption, the presence of debris, loss of the foot arch, traces of previous surgical interventions.

Anatomical classification by Sanders and Frykberg differentiates five areas of foot damage.<sup>17</sup>

- I (15%) lesions at the level of the forefoot, affecting the metatarsophalangeal (MTP) and interphalangeal (IP) joints.
- II (40%) affecting the tarsometatarsal joint (TMT). Lisfranc joint.
- III (30%) affecting the cuneonavicular, talonavicular, and calcaneocuboid joints. Chopart joint.
- IV 10%) affecting the ankle joint.
- V (5%) affecting th ecalcaneus.

According to the American Orthopedic Foot and Ankle Society, an optimal manner of treating various lesions referred to as Charcot neuroarthropathy still evokes therapeutic controversies. It is one of the two most often discussed problems in this profession.<sup>18</sup>

The most common cause of Charcot osteoarthropathy is diabetes mellitus. The most common location of lesions is the foot. Unfortunately, in most cases, accurate diagnosis is significantly delayed. In Pakarinen's observation, the time to accurate diagnosis was 29 weeks after emergence of first symptoms [19]. In another study, the delay in diagnosis was 10 weeks.<sup>19</sup>

Appropriate treatment in advanced Charcot neuropathic osteoarthropathy is still a great therapeutic challenge. One of the available ways of Charcot foot treatment is an orthopedic operation. During an open surgery, any possible dislocation or subluxation of foot joints can be corrected. After repositioning of the joints, internal or external stabilization is used. Inserting an implant into foot bones is considered by many to be an unjustified practice.

In most cases, diabetic foot is treated conservatively. After initial termination of the inflammatory process, necrotic and ischaemic tissues are removed. Unfortunately, most cases of complicated diabetic foot require more radical procedures. In many patients, limbs need to be amputated below the level of talocrural joint. Such surgeries are referred to as minor amputations. Radical procedures at the level of the thigh or shin are called major amputations.

An optimal management in cases of Charcot neuropathic osteoarthropathy still evokes therapeutic controversies. Some patients require an orthopedic intervention with the use of bone connecting materials. A significant group of patients is treated conservatively due to an increased risk of infectious complications and coexistence of systemic complications of diabetes. Any form of diabetic foot is a real threat to lower limb amputation. A special case of diabetic neuropathy is Charcot arthropathy. Deformation of the anatomy of the foot and impairment of its functioning increase the risk of various complications. Therefore, it is important to take early and appropriate multidisciplinary care of a foot with 'special needs'. In the above example, the immediate use of negative pressure treatment protected the structure of the foot from infection in Charcot arthropathy, as well as allowed for an effective healing of the wound.

### **IV. CONCLUSIONS**

As shown in the example above, the use of efficient methods of negative pressure therapy can be a recommended

[2] J.-M. Charcot, "Sur quelques arthropathies qui paraissent dependre d'une lesion du cerveau ou de la moelle epiniere," Arch Physiol Normale Pathol., vol. 1, pp. 161–178, 1868. compromise between radical surgical treatment and conservative, expectant management. In many cases, negative pressure therapy inhibits further foot damage. Negative pressure therapy does not, in any way, supersede other available therapeutic possibilities but it remains the only effective method of treatment for many patients.

### REFERENCES

- [1] H. X. Gao, E. E. Regier, and K. L. Close, "International diabetes federation world diabetes congress 2015." 2016.
- [3] E. Gouveri and N. Papanas, "Charcot osteoarthropathy in diabetes: a brief review with an emphasis on clinical practice," *World journal of diabetes*, vol. 2, no. 5, p. 59, 2011.
- [4] S. Malhotra, E. Bello, and S. Kominsky, "Diabetic foot ulcerations: biomechanics, charcot foot, and total contact cast," vol. 25, no. 2, pp. 66–69, 2012.
- [5] N. L. Petrova, C. Moniz, D. A. Elias, M. Buxton-Thomas, M. Bates, and M. E. Edmonds, "Is there a systemic inflammatory response in the acute charcot foot?" *Diabetes Care*, vol. 30, no. 4, pp. 997–998, 2007.
- [6] S. N. Eichenholz, "Charcot joints," Springfield, IL, USA.
- [7] K. A. Chisholm and J. M. Gilchrist, "The charcot joint: a modern neurologic perspective," *Journal of clinical neuromuscular disease*, vol. 13, no. 1, pp. 1–13, 2011.
- [8] A. I. Vinik and D. Ziegler, "Diabetic cardiovascular autonomic neuropathy," *Circulation*, vol. 115, no. 3, pp. 387–397, 2007.
- [9] S. Gilbey, H. Walters, M. Edmonds, A. Archer, P. Watkins, V. Parsons, and A. Grenfell, "Vascular calcification, autonomic neuropathy, and peripheral blood flow in patients with diabetic nephropathy," *Diabetic medicine*, vol. 6, no. 1, pp. 37–42, 1989.
- [10] P. Watkins, "Foot blood flow in diabetic neuropathy," 1983.
- [11] P. Watkins and M. Edmonds, "Sympathetic nerve failure in diabetes," *Diabetologia*, vol. 25, no. 2, pp. 73–77, 1983.
- [12] T. S. Purewal, D. E. Goss, P. J. Watkins, and M. E. Edmonds, "Lower limb venous pressure in diabetic neuropathy," *Diabetes care*, vol. 18, no. 3, pp. 377–381, 1995.
- [13] M. J. Young, A. Marshall, J. E. Adams, P. L. Selby, and A. J. Boulton, "Osteopenia, neurological dysfunction, and the development of charcot neuroarthropathy," *Diabetes Care*, vol. 18, no. 1, pp. 34–38, 1995.
- [14] N. Petrova, A. Foster, and M. Edmonds, "Calcaneal bone mineral density in patients with charcot neuropathic osteoarthropathy: differences between type 1 and type 2 diabetes," *Diabetic medicine*, vol. 22, no. 6, pp. 756–761, 2005.
- [15] W. P. Grant, R. Sullivan, D. E. Sonenshine, M. Adam, J. H. Slusser, K. A. Carson, and A. I. Vinik, "Electron microscopic investigation of the effects of diabetes mellitus on the achilles tendon," *The Journal of foot and ankle surgery*, vol. 36, no. 4, pp. 272–278, 1997.
- [16] S. Rajbhandari, R. Jenkins, C. Davies, and S. Tesfaye, "Charcot neuroarthropathy in diabetes mellitus," *Diabetologia*, vol. 45, no. 8, pp. 1085–1096, 2002.
- [17] L. Sanders, "Diabetic neuropathic osteoarthropathy: the charcot foot," *The high risk foot in diabettes mellitus*, 1991.
- [18] M. Assal and R. Stern, "Realignment and extended fusion with use of a medial column screw for midfoot deformities secondary to diabetic neuropathy," *JBJS*, vol. 91, no. 4, pp. 812–820, 2009.
- [19] R. S. Dechent, C. R. Alcárcel, V. P. Romaguera, A. M. Caamaño, and F. A. Arana, "Role of the general surgeon in the early diagnosis and treatment of charcot'foot," *Cirugía Española (English Edition)*,
- vol. 93, no. 5, pp. 320-325, 2015.

## Negative pressure wound therapy in a chronic radiation dermatitis of the scalp.

Tomasz Banasiewicz, Wojciech Francuzik

### **CASE REPORT**

*Abstract*— The adverse reactions of late tissue damage in irradiated patients may range from bothersome symptoms that negatively affect their quality of life to severe life-threatening complications. We describe the case of a female patient, EM, 54 years old who presented with chronic radioation dermatitis on her scalp following radiotherapy (60 Gy in 30 fractions over 6 weeks) for a meningioma of the right frontal region.

We decided to introduce the negative pressure wound therapy (NPWT) with a portable Avelle<sup>TM</sup> system (Convatec; UK) in a continuous therapy mode with -80 mmHg vacuum. The dressing was subsequently applied directly on the skin of the skull and braced with extra adhesive strips and changed every 3 days (3 changes in total). During the therapy we didn't observed any side-effects or complications, system was well tolerated by the patient and lead to the improvement of the wound promoting the granulation and decreasing the exudate from the wound.

*Keywords*—venous ulcers, negative pressure wound therapy, chronic wound, chronic venous insufficiency, skin graft, silver, pain

### I. INTRODUCTION

C EVERE skin, soft tissue and bone infections are delayed Complications of irradiation of the skull in the course skull and brain tumor radiotherapy.<sup>1</sup> The adverse reactions of late tissue damage in irradiated patients may range from bothersome symptoms that negatively affect their quality of life to severe life-threatening complications.<sup>2</sup> In patients with advanced necrosis it may lead to severe tissue and bone defects, with vast exposure of the dura mater surface and severe infections.<sup>3</sup> Up to 95% of patients who undergo irradiation develop adverse skin lesions.4 Treatment of the radiotherapy induced skin, soft tissue, and bone adverse lesions is complicated, therefore prolonging the healing process and negatively impacting the patient's quality of life.<sup>5</sup> Topical interventions to prevent acute radiation dermatitis in head and neck cancer patients are still not effective and not routinely used.<sup>6</sup> This report follows the recommendations from the CARE Statement for writing case reports.<sup>7</sup>

Manuscript received 26.03.2018; revised 31.03.2018. This work did not receive any financial support. Authors declare no conflict of interest.

Author affiliations: Chair and Department of the General, Endocrinological Surgery and Gastrointestinal Oncology. On examination ,  $(\mathbf{TB})$ ; Department of Dermatology, Charité – Universitätsmedizin Berlin, corporate member of Freie Universität Berlin, Humboldt-Universität zu Berlin, and Berlin Institute of Health ,  $(\mathbf{WF})$ 

\*Correspondence to: Tomasz Banasiewicz: tbanasiewicz@op.pl

 Table I

 CHARACTERISTICS OF THE PATIENTS

Date	Event
10/2016	The diagnosis of a meningioma of the right frontal region
11/2016	The neurosurgical local tumor resection
12/2016	Beginning of the Radiotherapy
01/2017	Radiotherapy concluded (60 Gy in total) Patient observed
	redness of the scar and pruritus
10/2017	Patient observed redness of the scar and pruritus
11/2017	First ulceration formed on the scalp
11/2017	Subsequent ulceration formed in the next weeks
11/2017	Topical therapy sine effectu
12/2017	Hyperbaric therapy sine effectu
09/01/2018	Initiation of the negative pressure wound therapy
18/01/2018	Significant improvement of the clinical symptoms

### **II. PATIENT INFORMATION**

We describe the case of a female patient, EM, 54 y.o. who presented with a chronic non-healing wound on her scalp. The patient was diagnosed with a brain tumor in 2016 (meningioma of the right frontal region) and subsequently treated with the neurosurgical local resection followed by the postoperative radiotherapy (60 Gy in 30 fractions over 6 weeks) with good results, no side effects. The oncological therapeutic effect was satisfactory and at the time of the ambulatory admission at our department (1/2018) the patient showed no signs of recurrence of the malignancy.

In October 2017, the patient observed an irritation of the skin in the postoperative wound (scar) with itching and redness. Symptoms occurred 10 months after the last irradiation session. A few weeks later, the lesions transformed into a single ulcer 2 cm x 4 cm, and in the subsequent weeks additional ulcerations occurred. Patient reported for a visit in our office in January 2018.

The patients presented no other pathologies and concomitant diseases, no familial history of neoplasia, nor signs of cachexia were present. The patient didn't smoke and use alcohol.

### **III.** CLINICAL FINDINGS

In January 2018 patient was admitted to the outpatient Department of the General, Endocrinological Surgery and Gastrointestinal Oncology. On examination, there were 3 distinct longitudinal ulcers in various size, ranging between 2

Medigent.org @ DOI: 10.18487/npwtj.v5i1.41

cm and 6 cm in width. Ulcerations increased in depth and size in 2 preceding weeks exposing the bone with necrosis and soft tissue inflammation at the lesion borders (Fig. 1). The skin of the scalp appeared poikilodermic with telangiectases, hypo- and hyper-pigmentation, and atrophy. A yellowish hue indicating radiation elastosis was present. The wound bed was covered with a thick yellowish exudate secreting into the wound dressing (Fig. 2). The chronic radiation dermatitis was diagnosed based on a clinical examination and patient's medical history.

### IV. THERAPEUTIC INTERVENTION

Before the patient presented in our clinic, she underwent lesion debridement and the dense secretion was evacuated from the wound bed. Subsequently she was treated with the standard wound dressings (0,1% octenidine dihydrochloride and 2% phenoxyethanol wash and alginate wound dressings), changed 2 times daily without improvement. In December 2017, 6 weeks of hyperbaric therapy (5 x 60 minute sessions per week with 1,4-1,8 ATA pressure chamber) was introduced, again, without significant improvement.

We decided to introduce the negative pressure wound therapy (NPWT) with a portable Avelle<sup>TM</sup> system (Convatec; UK). The localization of the wounds proved problematic for the wound dressing application as it was difficult to provide a reliable seal for the negative pressure therapy system. We chose a Hydrofiber<sup>TM</sup> wound dressing of 12x21 cm (Avelle<sup>TM</sup>, Convatec, UK), cut in the middle to reduce its size and make the application easier. To provide a better seal for the system, a sealing "frame" of the stoma paste (Stomahesive, Convatec) was put on the surface of the Hydrofiber<sup>TM</sup> (Fig. 3). The dressing was subsequently applied directly on the skin of the skull and braced with extra adhesive strips, especially at the side that was previously cut, to secure it in place (Fig. 4).

We set the device initially to provide continuous mode therapy with -80 mmHg vacuum. We changed the wound dressing every 3 days (3 changes in total). At the first wound dressing change, we could still observe the signs of inflammation with pus secretion, erythematous skin irritation and the oedema of the soft tissues (Fig. 5). After another 3 days the oedema decreased significantly, similarly to the exudate secretion and the skin erythema. After the last dressing removal (9 days after the initiation of the NPWT) we observed no secretion, no soft tissue oedema, and minimal skin erythema (Fig. 6). Patient did not report pain or itching (which were moderately severe before). Patient was satisfied with the outcome and we decided together with the patient to repeat the course of the hyperbaric therapy where we referred her. The patient used the standard topical skin care with hypoallergenic, 10% urea containing emollients thereafter.

### V. DISCUSSION

Skin lesions in the course of radiotherapy are a common side effect, observed in various localizations and regions.<sup>8</sup> Every year, 1.2 million cancer patients receive radiation therapy in the United States only. Late radiation-tissue-injury

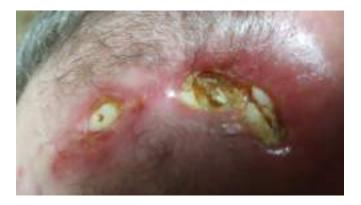

Figure 1. The scalp on admission the our department. Radiodermatitis with multiple skin lesions visible.

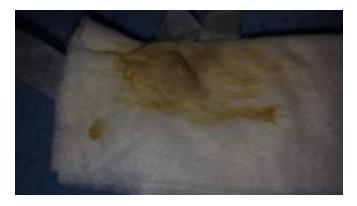

Figure 2. The standard gauze wound dresing after dressing change. Notice the significant amount of exudate.

occurs in an estimated 5-15% of these patients. Tissue injury can include skin necrosis, which can lead to chronic nonhealing wounds.<sup>9</sup> In severe cases, depending on localization, soft tissue necrosis, inflammation, and infection can also occur. Craniofacial radiation can lead to severe complicated wounds and, if used in childhood, to various abnormalities, from soft-tissue deficiency to osseous deformities.<sup>10</sup>

One of the effective method of treatment of complicated wounds is negative pressure wound therapy (NPWT). NPWT leads to the fast elimination of the septic conditions, improving the tissue vascularization, stimulating the fibroblast proliferation and migration, managing the wound exudation, and accelerating wound healing.<sup>11</sup> The use of this method has also been proved to improve the treatment results of severe surgical infections in neurosurgery.<sup>12</sup> One of the earliest reports describing treatment with vacuum assisted closure (VAC) therapy on complex cranial wounds was published by Andrews et al., where two patients with traumatic scalp injuries were successfully treated without any complications.<sup>13</sup> There are reports in the literature that describe the use of NPWT in scalp defects with exposed periosteum, and fewer reports describing defects in periosteum with exposed dura mater.3, 14

The NPWT is a more effective therapy for bone-exposed wounds than conventional gauze dressing therapy.<sup>15</sup> It can promote bone-exposed-wounds to heal by increasing collagen contents and angiogenesis while reducing inflammatory cells



Figure 3. The Hydrofiber^{TM} negative pressure wound dressing with a sealing stoma paste "frame".

infiltration, reducing wound infection rates, and inducing an ordered collagen arrangement.<sup>15</sup> In the head region NPWT can also be effectively used in patients with osteoradionecrosis.<sup>16</sup>

Described NPWT therapies in head and neck wounds mainly used the standard vacuum devices with canisters. Many studies in the last years confirmed the effectiveness of the disposable, canister-less negative pressure wound therapy system.<sup>17</sup> The results of the literature reviews show, that the portable, canisterless NPWT system meets or exceeds healing rates previously reported in the literature for canister-based systems.<sup>17</sup> This simple device enhancement offers a more portable NPWT option, particularly effective in the treatment of shallow wounds<sup>18</sup> and increases patient compliance.

In our case, we used the Avelle<sup>TM</sup> (Convatec; UK) system, recently introduced into the medical market.<sup>19, 20</sup> Avelle<sup>TM</sup> uses Hydrofiber<sup>TM</sup> dressings and the pressure used in therapy is a continuous -80 mmHg. The very common technical problem with application of the dressings, also NPWT dressing, is the curvature of the body region. Location of the NPWT system on the skull was uncertain, therefore, to avoid decompression, we decided to use the stoma paste. This modification, improved the seal and prolonged the time between wound dressing changes as described previously.<sup>21, 22</sup> It is most commonly combined with standard "big wound dressings" based on the polyurethane sponge and canister-

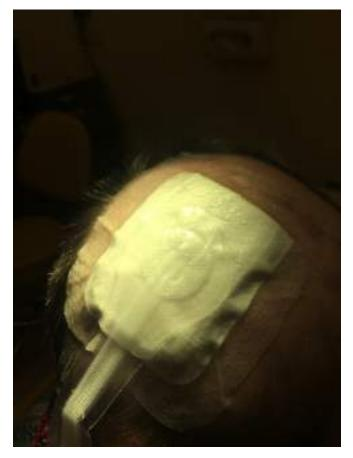

Figure 4. The scalp after introducing the portable negative pressure wound therapy system

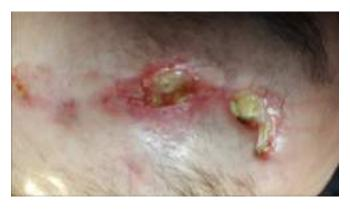

Figure 5. Therapeutic outcome after 2 wound dressing changes and 6 days of portable NPWT in a continuous mode of -80 mmHg.

based systems. There portable dressing systems may also be easily cut to obtain the optimal form and size for the wound bed. It is necessary to remember, that in such case the exudate collection volume will be lower, and the surgeon must account for that.

During the therapy we didn't observed any side-effects or complications, system was well tolerated by the patient and lead to the improvement of the wound promoting the granulation and decreasing the exudate from the wound.

To conclude, the portable NPWT can be successfully used in cases of complicated skull wounds with soft tissue and

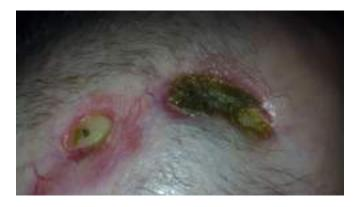

Figure 6. Therapeutic outcome after 3 wound dressing changes and 9 days of portable NPWT in a continuous mode of -80 mmHg.

bone defects. However, there are no data to determine the efficacy of this method relative to other wound healing methods. It should be remembered, however, that the NPWT allows to combine various therapeutic methods and poses a new option for the treatment of difficult no-healing skull wounds.

### VI. INFORMED CONSENT

The patient provided an informed consent for the publication of this case along with unidentifiable photographic material.

### REFERENCES

- [1] S. T. Gray, A. Lin, W. T. Curry, F. G. Barker, P. Busse, A. Sanan, D. G. Deschler, and D. T. Lin, "Delayed complications after anterior craniofacial resection of malignant skull base tumors," Journal of neurological surgery. Part B, Skull base, vol. 75, no. 2, p. 110, 2014.
- [2] K. A. Hutcheson, J. S. Lewin, D. A. Barringer, A. Lisec, G. B. Gunn, M. W. Moore, and F. C. Holsinger, "Late dysphagia after radiotherapybased treatment of head and neck cancer," Cancer, vol. 118, no. 23, pp. 5793-5799, 2012.
- [4] M. Spałek, "Chronic radiation-induced dermatitis: challenges and solutions," Clinical, cosmetic and investigational dermatology, vol. 9, p. 473, 2016.
- S. Bostock and J. Bryan, "Radiotherapy-induced skin reactions: as-[5] sessment and management," British Journal of Nursing, vol. 25, no. 4, pp. S18-S24, 2016.
- E. B. Ferreira, C. I. Vasques, R. Gadia, R. J. Chan, E. N. S. Guerra, [6] L. A. Mezzomo, G. D. L. Canto, and P. E. D. dos Reis, "Topical interventions to prevent acute radiation dermatitis in head and neck cancer patients: a systematic review," Supportive Care in Cancer, vol. 25, no. 3, pp. 1001-1011, 2017.
- [7] J. J. Gagnier, G. Kienle, D. G. Altman, D. Moher, H. Sox, and D. Riley, "The care guidelines: consensus-based clinical case reporting guideline development," Journal of medical case reports, vol. 7, no. 1, p. 223, 2013.

- [3] T. BANASIEWICZ, B. SOKÓŁ, J. BILSKA-STOKŁOSA, B. MAŃKOWSKI, K. ZASTAWNA, W. LEDWOSIŃSKI, W. LIBERT, and K. OSMOLA, "Zastosowanie urgotul® ag/silver jako warstwy pośredniej w leczeniu zakażenia tkanek miękkich i kości czaszki z wykorzystaniem terapii podciśnieniowej-opis przypadku." Leczenie Ran, vol. 14, no. 1, 2017
- [8] J. Lee, W. Park, D. H. Choi, S. J. Huh, I.-R. Kim, D. Kang, and J. Cho, "Patient-reported symptoms of radiation dermatitis during breast cancer radiotherapy: a pilot study," Quality of Life Research, vol. 26, no. 7, pp. 1713-1719, 2017.
- [9] Z. Borab, M. D. Mirmanesh, M. Gantz, A. Cusano, and L. L. Pu, "Systematic review of hyperbaric oxygen therapy for the treatment of radiation-induced skin necrosis," Journal of Plastic, Reconstructive & Aesthetic Surgery, vol. 70, no. 4, pp. 529-538, 2017.
- [10] K. A. Allam, A. A. Lim, A. Elsherbiny, J. P. Bradley, and H. K. Kawamoto, "Radiation-induced craniofacial deformities: A new classification and management algorithm," Journal of Plastic, Reconstructive & Aesthetic Surgery, vol. 66, no. 8, pp. 1088–1095, 2013.
- [11] A. K. Powers, M. T. Neal, L. C. Argenta, J. A. Wilson, A. J. DeFranzo, and S. B. Tatter, "Vacuum-assisted closure for complex cranial wounds involving the loss of dura mater: report of 5 cases," Journal of neurosurgery, vol. 118, no. 2, pp. 302-308, 2013.
- [12] U. Subotic, W. Kluwe, and V. Oesch, "Community-associated methicillin-resistant staphylococcus aureus-infected chronic scalp wound with exposed dura in a 10-year-old boy: vacuum-assisted closure is a feasible option: case report," Neurosurgery, vol. 68, no. 5, pp. E1481-E1484, 2011.
- [13] B. T. Andrews, R. B. Smith, D. P. Goldstein, and G. F. Funk, "Management of complicated head and neck wounds with vacuumassisted closure system," Head & neck, vol. 28, no. 11, pp. 974-981, 2006
- [14] O. Ahmed, C. M. Storey, S. Zhang, M. R. Chelly, M. S. Yeoh, and A. Nanda, "Vacuum-assisted closure of necrotic and infected cranial wound with loss of dura mater: a technical note," Surgical neurology international, vol. 6, 2015.
- [15] L. Chen, G. Li, S. Liu, X. Ma, X. Li, Y. Su, and S. Guo, "Comparison of negative pressure wound therapy and conventional therapy for cranial bone-exposed wounds in rabbits," Annals of plastic surgery, vol. 79, no. 4, pp. 397-403, 2017.
- [16] D.-m. Zhang, Z.-h. Yang, P.-l. Zhuang, Y.-y. Wang, W.-l. Chen, and B. Zhang, "Role of negative-pressure wound therapy in the management of submandibular fistula after reconstruction for osteoradionecrosis," Journal of Oral and Maxillofacial Surgery, vol. 74, no. 2, pp. 401-405, 2016.
- [17] M. Malmsjö, E. Huddleston, and R. Martin, "Biological effects of a disposable, canisterless negative pressure wound therapy system," Eplasty, vol. 14, 2014.
- [18] T. E. Serena and J. S. Buan, "The use of a novel canister-free negativepressure device in chronic wounds: A retrospective analysis." Advances *in skin & wound care*, vol. 29, no. 4, pp. 165–168, 2016. [19] F. Duteille, E. Sharp, and C. Traynor, "The avelle npwt system,"
- Journal of wound care, vol. 27, no. Sup3, pp. S14-S16, 2018.
- [20] E. Sharp, "Avelle npwt system: frequently asked questions." Journal of wound care, vol. 27, no. Sup3, p. S24, 2018.
- [21] M. J. Karadsheh, J. Nelson, and R. Wilcox, "The application of skin adhesive to maintain seal in negative pressure wound therapy." Wounds: a compendium of clinical research and practice, vol. 27, no. 9, pp. 244-248, 2015.
- [22] M. Kicińska, D. Błażejewska, and T. Banasiewicz, "Negative pressure wound therapy use in the treatment of patient with an active process of anal cancer in order to the further treatment-case report." Negative

Pressure Wound Therapy Journal, vol. 3, no. 1, 2016.

## A simple and low-cost technique of creating a Negative Pressure Wound Therapy (NPWT) machine on the example of a severe phlegmon of lower limb in lower socio-economic area.

Marcin Kiszka, Filip Kazubski, Magdalena Maj, Tomasz Banasiewicz

**CASE REPORT** 

Abstract—The Negative Pressure Wound Therapy (NPWT) is an approved method of healing lower extremity ulcers of various origin, accelerating the wound closure process, thus decreasing the hospital-stay time and lowering the cost of the treatment. Although it is scarcely needed in developing countries such as Kenya, there is a lack of official supplier of the NPWT equipment. We present an improvised method of constructing a reliable and effective NPWT dressing from widely available tools in a case of treating a post-traumatic phlegmon in an HIVpositive patient with good outcomes. Improvised NPWT may provide an effective treatment of chronic wounds regardless of their origin and may be successfully used in low-income parts of the world.

*Keywords*—improvised negative pressure wound therapy, negative pressure wound therapy, phlegmon

### I. INTRODUCTION

T HE Negative Pressure Wound Therapy (NPWT) is an approved method of healing lower extremity ulcers of various origin, accelerating the wound closure process,<sup>1</sup> thus decreasing the hospital-stay time and lowering the cost of the treatment.<sup>2</sup> Unfortunately, many developing countries such as Kenya lack an official supplier or producer of commercial NPWT equipment. The import of such could be an option, but as the insurance or reimbursement is very limited and most of the time patients have to pay for medical care themselves,<sup>3</sup> it is very unlikely to become a standard of care. The goal of this case report is to demonstrate a working NPWT set using materials that are economically and commercially available in these countries.

### II. CASE REPORT

A 30-year-old man was admitted to Bishop Kioko Catholic Hospital in Machakos, Kenya with an ulceration of the left lower limb, which developed as a result of an injury that had happened a month earlier. He denied applying any dressing to the wound, nor disinfecting it. The patient complained of the itching sensation while the infection was spreading to the subcutaneous area. He decided to ask for medical care only after the ulceration started to impede his work.

On admission, the patient was in good general condition, he didn't demonstrate fever, general malaise, tachycardia nor tachypnoea. He was oriented to person, place and time. The examination of his leg revealed tenderness, swelling and increased warmth. There was an open wound in the lower third of the patient's crus with palpable subdermal abscesses and visible purulent leakage. He was diagnosed with cellulitis by the local physician. He was a known HIV-positive patient, although a CD4-count or the date of diagnosis was unknown. He denied having any other comorbidities. The patient had the subdermal abscesses drained and received an intravenous antibiotics treatment. He also had the dressings changed every 2 days. The worsening of the clinical symptoms progressed and the subdermal inflammation has spread. A week later a new diagnosis of phlegmon was proposed (Fig. 1) and a more aggressive line of treatment was introduced.

After a week of such treatment, we decided to apply a self-made NPWT dressing to accelerate the healing process. Our NPWT dressing was made of (Fig. 2):

- a typical dishwashing foam, sterilized in the steam autoclave with its upper, abrasive layer removed
- a breakfast foil, sterilized by bathing in apovidone solution for half an hour
- a surgical suction machine, with a sterilization tube.

After thorough wound bed preparation the foam was cut to fill in the biggest wound, then the suction tube was placed onto it. One person was stabilizing the tube and the other covered the whole crus with foil. A few more layers of the foil were used to ensure robustness between the foam and the suction tube. Finally, the suction tube was connected to the suction machine. Due to the foil transparency, we were able to check whether the negative pressure was properly applied. There was no evidence of leakage, thus we set the negative pressure to continuous -0.2 kPa, which is an equivalent

Medigent.org @ DOI: 10.18487/npwtj.v5i1.36

Manuscript received 31.01.2018; revised 31.03.2018. This work did not receive any financial support. Authors declare no conflict of interest.

Author affiliations: Students Research Group Leczymy z Misją, Poznań University of Medical Sciences , (MK, FK) ; Angiodiabetica Center for Diabetic Foot and Vascular Diseases, Poznan, Poland, (MM) ; General and endocrine surgery and gastroenterological oncology department, Heliodor Swiecicki Clinical Hospital at the Karol Marcinkowski Medical University in Poznan, (TB)

<sup>\*</sup>Correspondence to: Marcin Kiszka: marcin.kiszka.op.pl

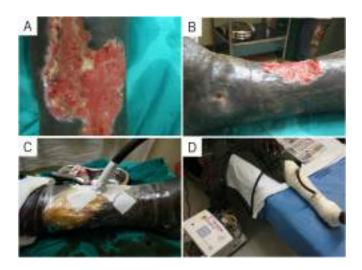

Figure 1. Components of the improvised NPWT, a dishwashing foam and a breakfast foil were used. B) Wound bed prepared for NPWT. c) A foam, breakfast foil and suction tube applied.D) A completed dressing

to -150 mmHg and observed the system for any signs of pressure drops. The patient did not report any discomfort during the treatment. He could move to the suction unit without interrupting the work of the device. 3 days later, we revised the wound and noticed a significant vascularization and granulation on over half of the wound's surface. There was less pus, the inflammation did not progress and the healing process after those 3 days was faster compared to the previous 1 week of moist dressing therapy. The exudate diminished and inflammation shrank.

The healing process was rapid and uncomplicated. The patient was discharged in a stable condition shortly afterward on his own demand. The reason was his economical status. Because of that, we could not continue our improvised NPWT. We could observe his recovery when he came every 2 days for the dressing change and debridement for the next 2 weeks until the time we had to leave Kenya (Fig. 3). Unfortunately, we could not witness his full recovery, nor had we any contact to confirm it.

### **III. DISCUSSION**

It has been reported that a low-cost negative pressure wound therapy can be beneficial to the patients with chronic wounds of the lower extremity in lower socioeconomic groups.<sup>4</sup> In comparison to our study, it was based on an Indian population and the negative pressure was achieved by connecting the suction tube to a vacuum in the wall, not to the suction machine. Despite its adequacy, it has to be stated that the study had to be withdrawn because of the lack of ethics committee approval. The lack of support from official producers is only one of many obstacles to implement NPWT in Sub- Saharan medical facilities successfully. Collection, preparation, and adjustment of the whole improvised NPWT machine lasted a whole day long. Covering the wound took almost an hour itself due to the technical difficulties. The local medical staff definitely needs a thorough training in NPWT and chronic wound therapy. However, we still believe

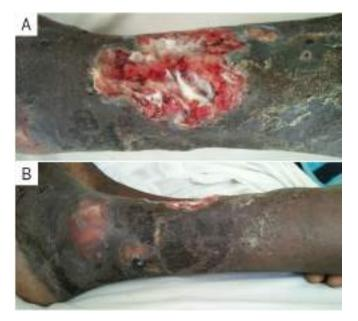

Figure 2. A) Anterior view of the wound. B) A view of the wound laterally. Arrow points to an abscess

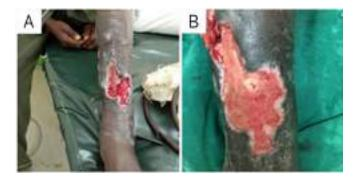

Figure 3. A) The wound after 3 days of continuous NPWT. C) The wound a week later, after debridement and dressing change.

that concerning the great percentage of diabetic foot and limb amputations,<sup>5</sup> pressure ulcers,<sup>6</sup> and a high percentage of HIV-positive individuals in Kenyan population<sup>7</sup> introducing the NPWT would be beneficial for patients and medical workers alike.

A limitation of this study was our inability to follow-up on the patient's recovery.

### **IV. CONCLUSIONS**

Improvised NPWT may provide an effective treatment of chronic wounds regardless of their origin and may be successfully used in low-income parts of the world.

### REFERENCES

- [1] M. Yao, M. Fabbi, H. Hayashi, N. Park, K. Attala, G. Gu, M. A. French, and V. R. Driver, "A retrospective cohort study evaluating efficacy in high-risk patients with chronic lower extremity ulcers treated with negative pressure wound therapy," *International wound journal*, vol. 11, no. 5, pp. 483–488, 2014.
- [2] J. Apelqvist, D. G. Armstrong, L. A. Lavery, and A. J. Boulton, "Resource utilization and economic costs of care based on a randomized trial of vacuum-assisted closure therapy in the treatment of diabetic foot wounds," *The American Journal of Surgery*, vol. 195, no. 6, pp. 782– 788, 2008.

- [3] C. J. Rademaker, B. O. Bebe, J. van der Lee, C. Kilelu, and C. Tonui, "Sustainable growth of the kenyan dairy sector: a quick scan of robustness, reliability and resilience," 2016.
- [4] Z. Ali, A. Anjum, L. Khurshid, H. Ahad, S. Maajid, and S. A. Dhar, "Retracted article: Evaluation of low-cost custom made vac therapy compared with conventional wound dressings in the treatment of nonhealing lower limb ulcers in lower socio-economic group patients of kashmir valley," *Journal of orthopaedic surgery and research*, vol. 10, no. 1, p. 183, 2015.
- [5] M. Azevedo and S. Alla, "Diabetes in sub-saharan africa: kenya, mali,

mozambique, nigeria, south africa and zambia," *International journal of diabetes in developing countries*, vol. 28, no. 4, p. 101, 2008.

- [6] L. L. Carter, "Plastic surgery for the nonplastic surgeon in the low-resource setting," pp. 555–582, 2017.
- [7] W. K. Maina, A. A. Kim, G. W. Rutherford, M. Harper, B. O. K'Oyugi, S. Sharif, G. Kichamu, N. M. Muraguri, W. Akhwale, and K. M. De Cock, "Kenya aids indicator surveys 2007 and 2012: implications for public health policies for hiv prevention and treatment," *Journal of acquired immune deficiency syndromes (1999)*, vol. 66, no. Suppl 1, p. S130, 2014.



## Jednorazowy system do Podciśnieniowej Terapii Ran



ConvaTec Polska Sp. z o.o., al. Armii Ludowej 26, 00-609 Warszawa, tel. (22) 579 66 50 Jezplatna linia informacyjna: 800 120 093, www.convatec.pl, dzial.pomocy@convatec.com M/® - oznacza zastrzeżony znak towarowy ConvaTec Inc. ©2017 ConvaTec Inc.



### Xydalba\* (dabavangno)

Skild il postać farmaceutyczna: substanija czynna – dabawancyna. Ndalba 500 mg prozek do spozugitania koncentutu soztworu do inkuzi. Każda hoka zawiera 500 mg dabawancyny w postaci dabawancyny v konovodinku. Po othwateriu kaśty militrzewire 20 mg dalowanymy. Rozeniczony rzztwie do intuzi mus mieć końcowe stytenie od 1 mg/mi do 5 mg/mi dalowanymy. Wskazania: Produkt ieczniczy /gdalow jest wskazany w leczeniu estych balterypych takażeń skiery i Names miętkich (ang, acare bacteriai skim and skim gructure infections, ABSSS) u obsolych. Dawkowanie i spotób podzwania: Darodi Zalecana dawko dalkowancjeny u derokych pacjentów z ABSSS) to 1500 mg podzware albu w Infuzijako davika pojedynuze 1500 mg, albo 1000 mg, a watępnie po tygodniu 500 mg. A<u>vojenu w wielo podzatem</u>. Dostorowywanie daviki nie jest konieszne. U <u>pojentów czabaveniami czymoto neest</u>. Doctosowywanie dawki nie jest kanieszne u pacjentów z kapodnomi lath umlańowanomi zabazeniumi czymnaści nerek Nihers kreatyniny 30 mUmin do 79 mUmin do poddawanych hemodiałcie 🗄 szy w tygochiu); daławancyna msze był podawana bez względzuna czas hemodiałczy. U pacjentów z przewiekłymi zaburzeniami czymności newii, u których klinews kestyniny wynasi < 30 mil/min i itórzy nie sq equilable polylawar-bemodalute, salecary schemat davisowaria talbawariciny raz w tygodniu natety ornejszy; do dawli 250 mg, a kantypnie po tygodniu o 125 mg. Ugacjentów zrabazeniami ozynastio wytoby: Distosowywanie dawki dabawancywy ne jest zalecane o pocjentów z łagodnymi zaburzeniami czysności wątróby (stopień k w Karyfikacji Childa-Pugha); Nakcy zachować ostrółność, przepisując dabawancynę pacjentom z umierkowanymi łab ciędzimi zabarzeniami czymości wysody toopreń 8 i C.w. Nasyfikacji Childa-Pugna), ponieważ niemą danych umośliwiających akreślenie właściwego dawkowania. Dojeci i inkotzec, Nie skreślono jeszcze bezpieczeństwa an skuteczneści stosowania. dalbawangny a dzieci w wieka od urudzenia do pontalij. Til lat. Spasob podania: Podavie dog/we Produkt Acavicay Xyda/ba musi być odtworceyy, a następnie socieliczeny good podaviem w infuzij dog/wji przez 30 miest. Nakeży zapornać się z instrukcją dotyczącą odbwarzania i razcieńczania tego produkta leczniczego przed podaniem. Przeciwwskazania: Nadwradiworć na udostancję czywa lub na istrajobwiek substancję pomocniczą (mamritol 1642 %), lakoza jednowrdna, lowas solny (do ustalenia ph), sodu wodorotlenek (do ustalenia ph)) Specjalne ostrzeżenia i irodki ostrożności dot, stosowania: knakcje natwratiwnicy Podulit lectriczy liydalba należy z ostrożnością podawać pagentom, októrych wadorna, że są nadwadłiwi na inne glikopiegtych, ze woględu na możliwieć wystąpienia krzyżowej nadwrażliwości. Jeżek wystąpi stakcja alengiczna na produkt leczniczy liudalba, należy przerwać jego podawanie: Lastoward winistwe incente reaks alergaze; Beganka spowedowara przez Costydam definie: Podzas stosowaria pravie wuzystich antytotyków obserwowara związane z incentem przezwiakteryjnym zapalenie okręśnicy I torkomobileniaste zapalenie skrętnicy, których przebieg może być od kagodnego do zaprozajgorgo życiu. 2 tego woględa salnty brać pod awagę to tozpoznanie u pacjentów z bieganką wyrotpagog podcze lak po zakończenia leczenia dabawangne. W takich przypadkach najeży rozwszyć przewanie podawania dabawangny i zasterowanie leczenia wspornagagorgo poz specyficznego dla zakażenia Giornidom dźficie. U tych pacjentów rogdy nie najeży stosować probletow leczniczych hamujących przystatywe z krajusta Problet leczniczy. Xydałka podaje sę w infuzy dozylnej, z wykarzystaniem całkowiego 30-minutowego czecu trwania infuzji, w osłu zmienzalizowania ryzyka eatc) związanych z intuzyą. Szybkie intuzje dużylne przerówtakteryjnego głótopeptytku nogy przyczynić się do wystąpienia nakcji przyporniusjących "zespół czerwonego człowieka", kóry obej muje nagle zaczerwienienie górnych częsio ciała, polizywe, swyd i llub) wysyle, Zapiserzene pidawana intugi ub ję spowolnene man spowodować istępiene tych rakcj. Zabizzena czenności newić, htornacje dutyczec koreczności i bezpieczeństwa susowania dalbewanymy a pacjentów, których klienis kesztyniny wynani < 30 mil/min są ograniczine. Na podstawie sprudacji, dostosowywanie dawk jest konieczne s pacjentów z prowilektymi zaburzeniami czymneści orenk, u których klienis kesztyniny wynosi < 30 ml/min (którzy niesą rzystanie pośdawani lemodializie: Zdzawnia mieszanych jedi isię godejszowa obezność bakterii (zwo-ejernovch, pacjentów salety leczyć odpowednimi kłami przeciwbakteryjnymi działącymi so luktere Gran-ujerne. Osobroaztske sieważtwe. Zozowanie erdybistyków roze pomować samnażane dobrouztnijiw nieważliwych, lożeli podcas tespii wystąci nadkazenie, rokety wdrożyć odpowiednie postępowanie. Ograniczenia darwch klinicznych: Dane dotoczace bezpieczeństwa stosowania i skateczności falbawantowy w przypadku zastosowania wiesej nić dwóch dawek i w odstępie jednego twadniał sa ocraniczone. W kliuczówych badaniach w przypadku ABSSSI rodzaje lecznowch infekci były ograniczone jedynie do celkul Bsu/hdy, ropni i infekcji ran. Brak doswiadczenia dotyczącego stosowonia dalbawancyny w jeczeniu pocjettów z sknie obnizorgi odporrosliuj. Ciąża Haktacda: Mir ma danyth dotyczą sych atosowania dałtawancymy przez kubiety w ciąży. Bedania na zwietegsch wykazały taksyczne działanie na reprodukcję. Xydaltamie jest zaliszana w otrenie ciąży, o lik mie jest to bezwsząłężnie komieczne. Ne wiadomo, czy dułkowanyma przenika du mieta matki Imieka kudziego). Niemniej dokowancyma przenika du mieka samu szczanów karniących piesią i może również przenikać do mieka kudziego. Dałkawancyma nie wohłania się dolate po pošaniu douztnym niemniejnie nožna wykluzzyć wplewu dubawancym na flog załądkowo-jelitową oraz flog jamy ustrej karnicnego piersią niemowięcia. Należy podgać decyzję o kontynuacji zaprzestaniu karnienie piersią kib kontynuusju/zaptzestaniu iezeniu produktem Jydalka, biorąc pod uwogę konzyści z kamienia piersię dla niemowięcia osaz konzyści z terapii dla kobiety. Hodność, Sadania na zwierzętach wykazały obnitorą płodność. Potencjalne ryzyko, ra title raralmi schulde jest niemane. Działania niepożadane: Potarnowane prółu jest niemane w likie 2/3 badań klinicznych dubawancynę strzymało 2073 pacjentów. Nyla ma podawana albu w infuzj jako dawka pojedynicza 1500 mg, albo w dawte 1000 mg, a nestępne po typodniu w dawce 500 mg. Najczyćiej występującymi działaniami niepolądatomi występującymi u ≥ 1% pagimtów leczorych dalbawancym były melości (2,4%), biegunia (1,9%) oraz bóle ginwy (1,3%), i zwykłe niały lekkie lub uniankowane nasilenie. J<u>abelanczny wykar działań niepozytkrych</u> W farie 273 badań dinieznych z zastosowaniem dalbawancyny zkientyfikowane ponitsze stałania niepozytałanych. niepotądane podano zgodnie z klasyfikacją układow i racządów cozz według częstości występowania. Kategorie częstości występowania zostały opisnie zpodnie z następującymi normami: hadzo-częste (1/10), częste (1/10) da <1/10), rzałkie (1/1000 du < 1/100), bardzo rzadkie (1/10 000 du <1/1000).

Klasyfikacja ukladów i narządów	Częste	Rzadlie	Bardzo rzadkie
Zakadenia i zarabenia pasubytnicze		zakażenia grzybicze pochwy i sistmu, sakażenia dróg moczowych, infekcje grzybicze, rapalenie okogźnicy wywołane Osstrałum dróście, kandydzza jamy usznej	
Zaburzenia krwi i układu chłonnego		aremia tranboytaza, espinofila, leukoperia, neutroperia	
Zaburzenia układu immunologicznego			mskoje eruftaktoidale
Zaburzenia metabolizma i odżywiania		invite/acry apriys	
Zaburzenia psychiczne	ból gławy	bromnik	
Zaburzenia układu nerwowego		zibazenia sneku, zawrety glowy	
Zaburtenia naczyniawe		nagle iaczerwienienie, zapolenie żył	
Zaburzenia układu oddechowego, klatki piersiowej i śródpiersia		kaseel	sienz wiezń
Zaburoenia żołądka i jelit	mdekis, tiegunia	zapartie, bil brzacha, dyspepsja, sczucie dyskortlictu w janie brzusznej	
Zabutzenia skóry i tkanki podskórnej		Swigt, pokrywka	
Zaburzenia układu rozrodczego i piersi		Swigd strenu i podrwy	
Zaburzenia opólne i stany w miejscu podania		makaja ranggara z teknoja	
Badaria		zwiększona aktywność detydrogenazy mieszonowej we krwi, zwiększona aktywność antinotransfesiacy akrainowej, zwiększona aktywność antinotransfesicy aparaginianowej, zwiększona skrytenie kwasu maczowego we krwi, neprawidkowe wynik testu czynność wątnoby, twiętszona aktywność antinotransfesicz, zwiększona aktywność kośrazy zosobwej we krwi, zwiększona lożbu płytek krwi, zwiętszona ietywność antinotransfesicz, zwiększona aktywność erzymów wgrubowych, zwiększona aktywność gamma-gistamytoransfesicy	

(an wybranch dzalań niepozytawy); Dodonia osporychne związwe z klasy klów (Bonksyczność jest związwane pikopeptylu (winkurzyczy) i tekopianiny); u pojentów strzymujących w skrązenia lek nietoksyczny, taki jak aminoplikazy), typka otroksyczność mór był zwiększone. <u>Opisianie poderzewanych dzalań niepozydarych</u>, Po dopostzeniu probaku leczniczego du obritu istorne jest zgłasanie poderzewanych dzalań niepozydarych. Umożliwia to nieprzerware montorowanie stelanku korzyści de ryzyka szoowania probaku leczniczego. Osoby należące do factowego przonelu mełycznego powinny zgłasanie poderzewanych dzalań niepozydarych. Umożliwia to nieprzerware montorowanie stelanku korzyści de ryzyka szoowania probaku leczniczego. Osoby należące do factowego przonelu mełycznego powinny zgłasać, wszelkie poderzewane dzalania niepozydarych. Pozedzielej o stermu zgłasania. Podmiot odpowiedzialny: Duzita Therapentics international BJX. Spaces Zalalo II, Bartora Strzęniae 101, 1083 HN Armzerdan, The Metherlands. Przedstawiciel podmiotu odpowiedzialnego: Angelini Pharma Polska Sp. z o.n., ul. Poderiws 83, 05–352 tary, Polska, H. +48227028202 Pozwalenie na dopusaczenie do obortu; EU/1014/366/001. Kategoria dostępności: hpw. Przed zastowawaniem należy zapoznać się z zatwierdzoną Charakterystyką Produktu Leciniczego.

Angelini Pharma Polska Sp. z o.o.

ul. Podleśna 83, 05-552 Łazy, Polska Tel.: +48 227 028 200 Fax: +48 227 028 202 www.angelini.pl





udalb Xydalba 500 mg tank da sportadaw a lea tenera da indusi Debewancysa dam daplotpe

PIERWSZY, PODAWANY W 30-MINUTOWYM WLEWIE, 1-DAWKOWY ANTYBIOTYK STOSOWANY W LECZENIU ABSSSI<sup>1</sup>

de Bolia daterera 500 maj horeaciente regionacio dalla manedorica

from the local division of the local divisio bity of yowner's 20mg AND APPENDATE likes been with **Hower** which approxim State and caryn do to on a beside working some

Xydalba 500m

proszek do sporządzania koncentiatu roziworu doinhall

Dalbawancyna Podatie dolyine po odtworzaniu rosciericzeniu.

011/02/03/01/14



1. Charakterystyka Produktu Leczniczego Xydalba (dalbawancyna) z dnia 30.07.2017.